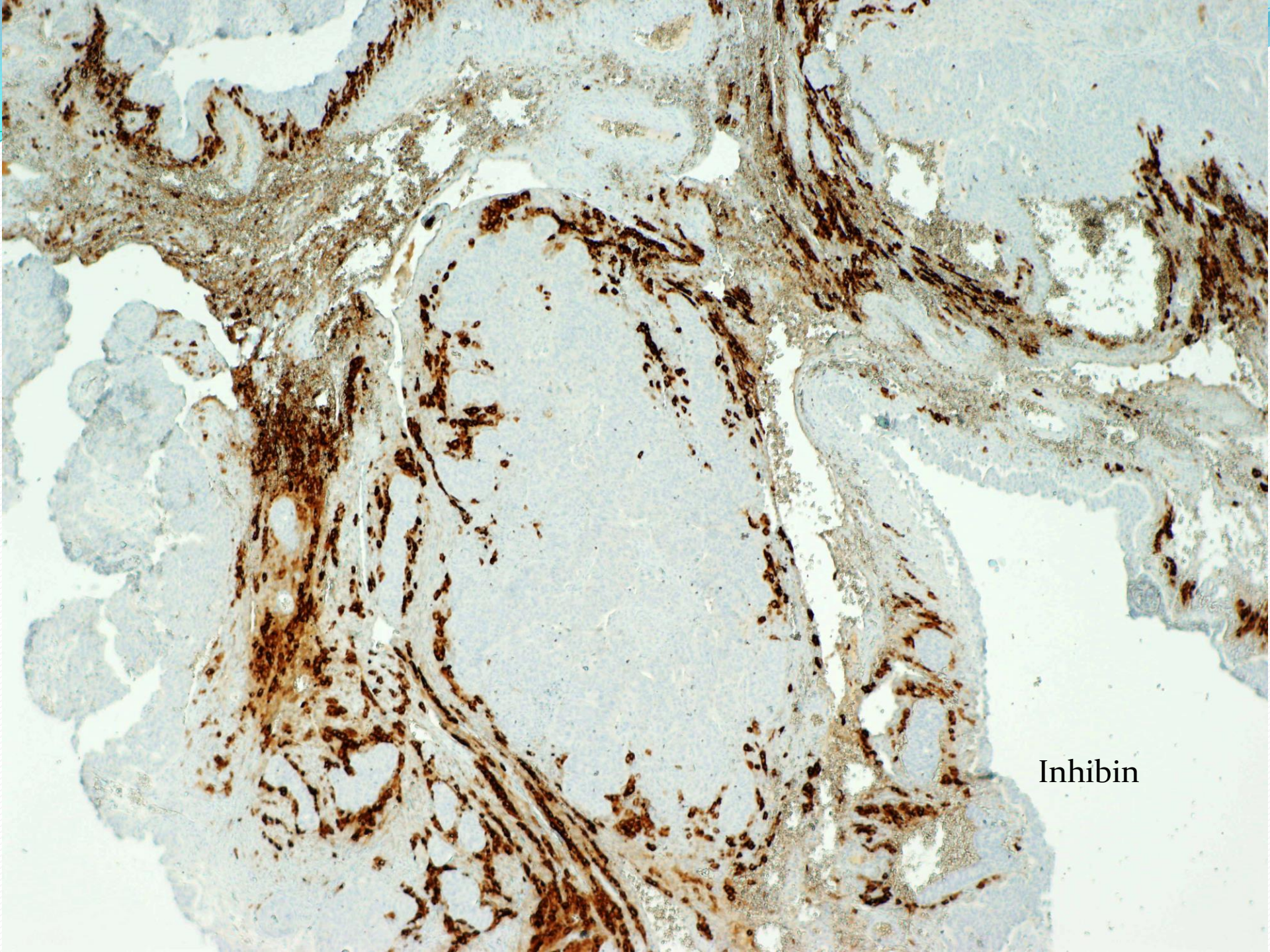
Inhibin

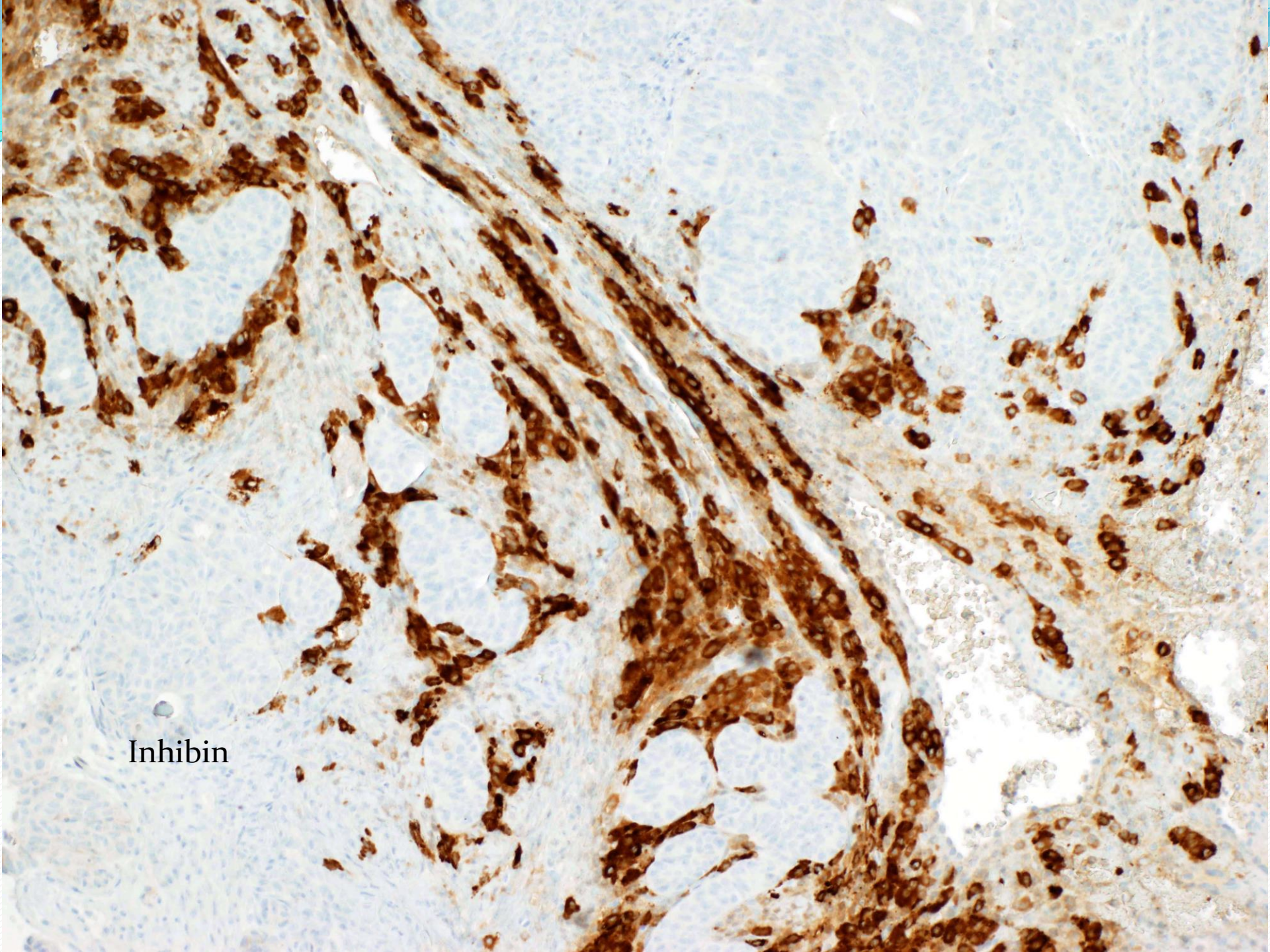
Inhibin

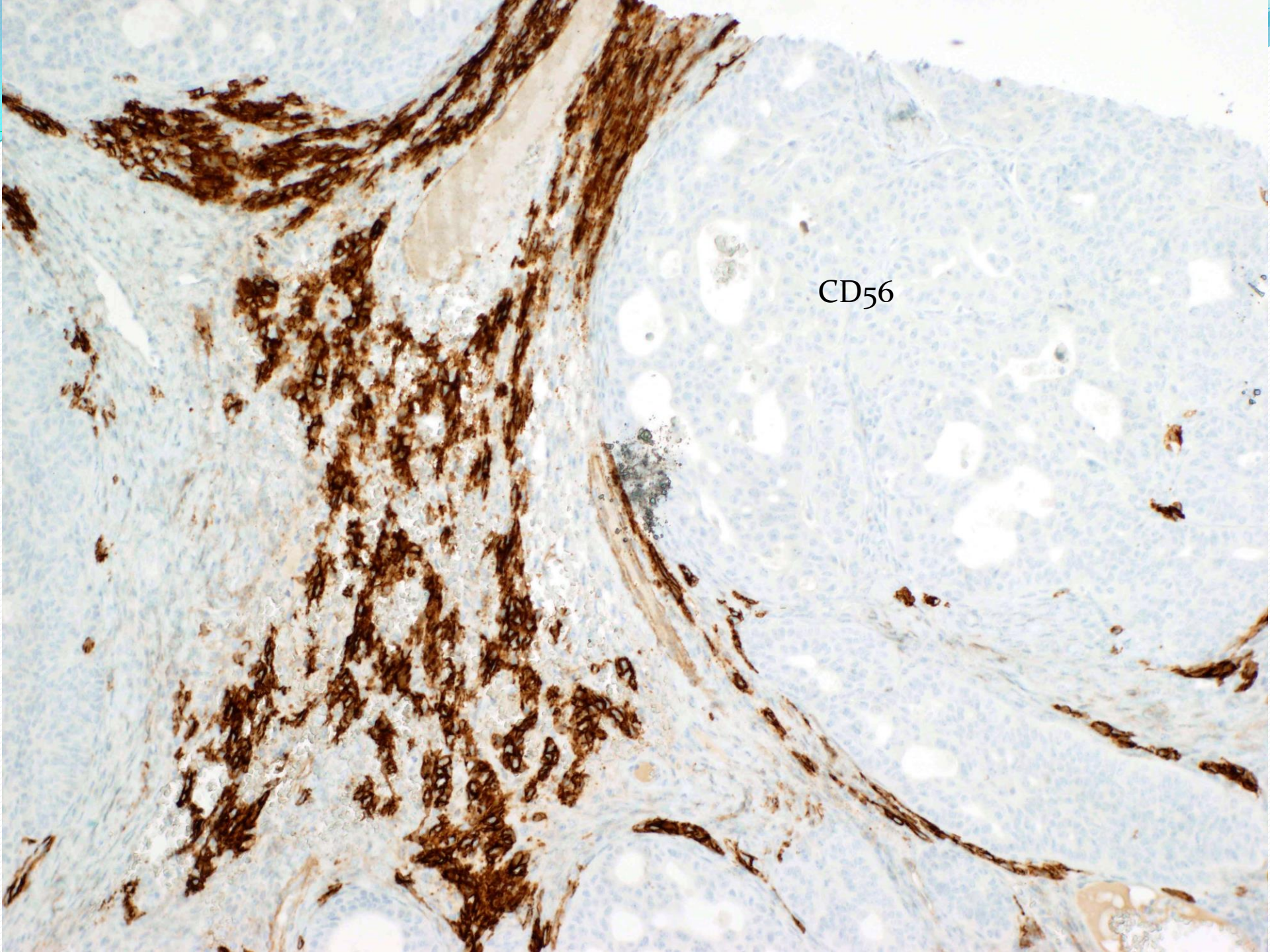
CD56

OVARIAN SERTOLIFORM ENDOMETRIOID CARCINOMA WITH FUNCTIONING STROMA

- (1) Sertoliform endometrioid carcinomas of the ovary: a clinicopathologic and immunohistochemical study of 13 cases. Ordi J, Schammel DP, Rasekh L, Tavassoli FA. Mod Pathol. 1999 Oct;12(10):933-40.
- (2) Hayasaka T, Nakahara K, Kojimahara T, Saito-Sekiguchi M, Motoyama T, Kurachi H. Endometrioid adenocarcinoma with a functioning stroma. J Obstet Gynaecol Res. 2007 Jun;33(3):381-3.

Gynecologic Pathology [skm/VCjan2016]
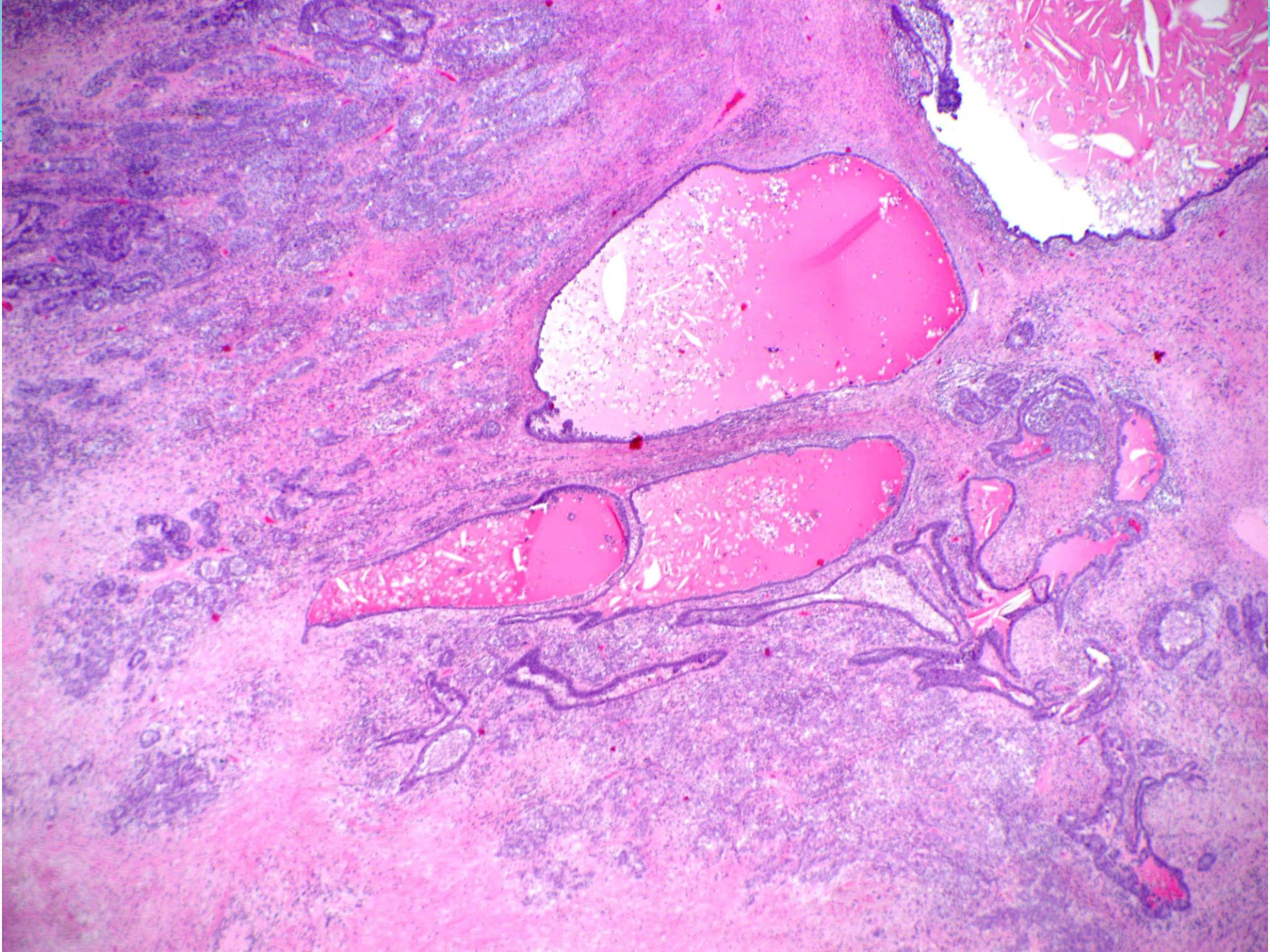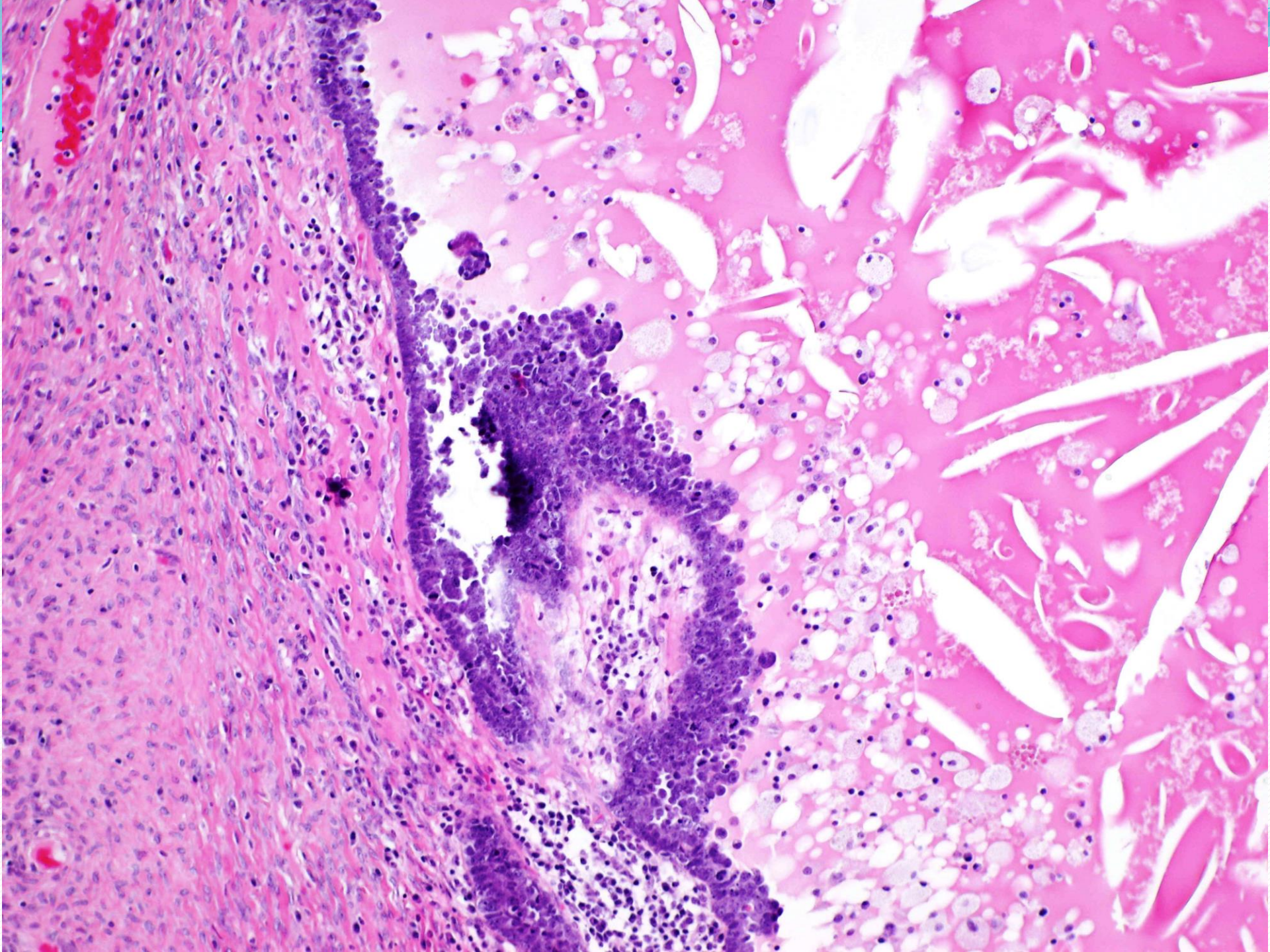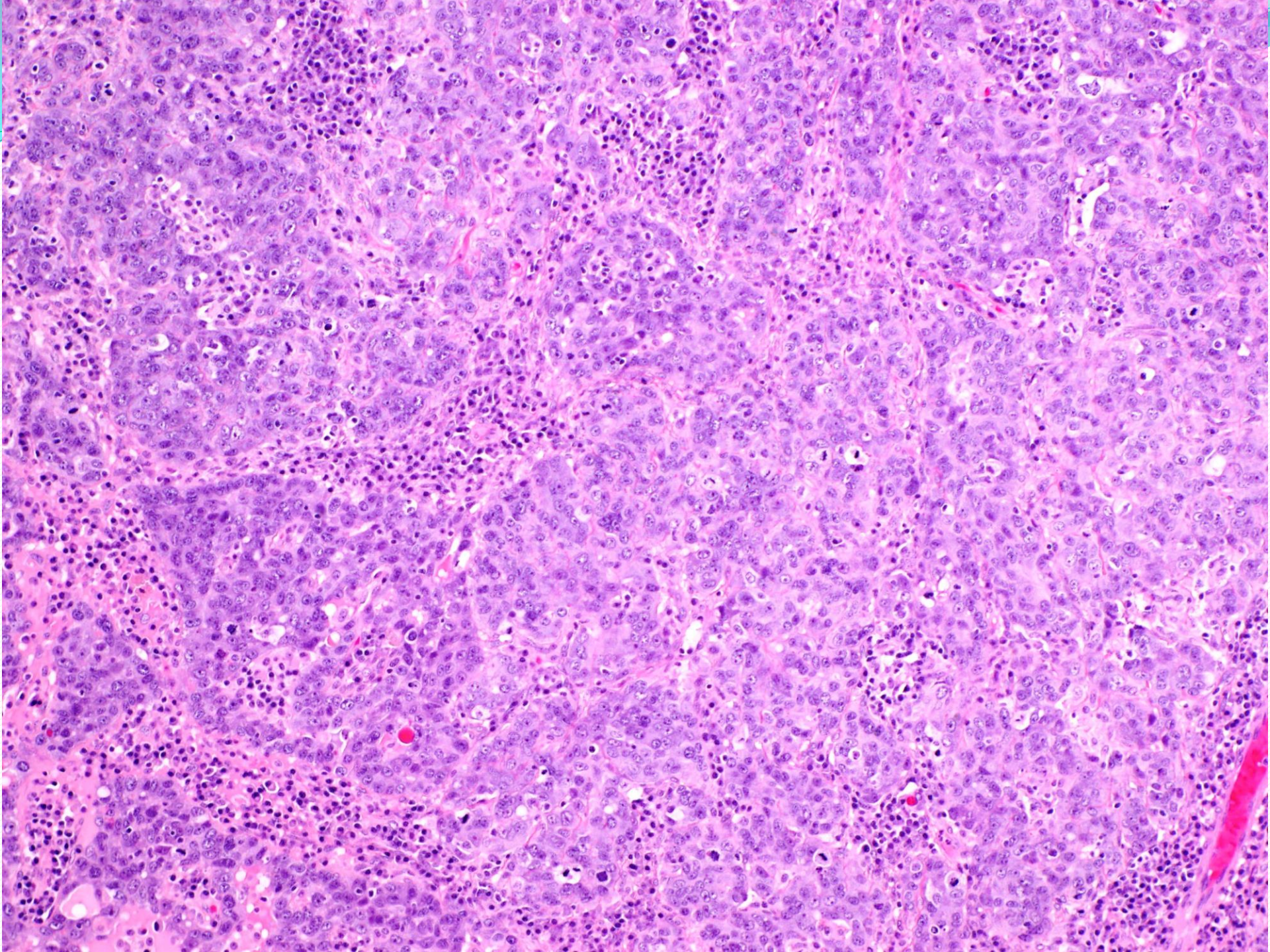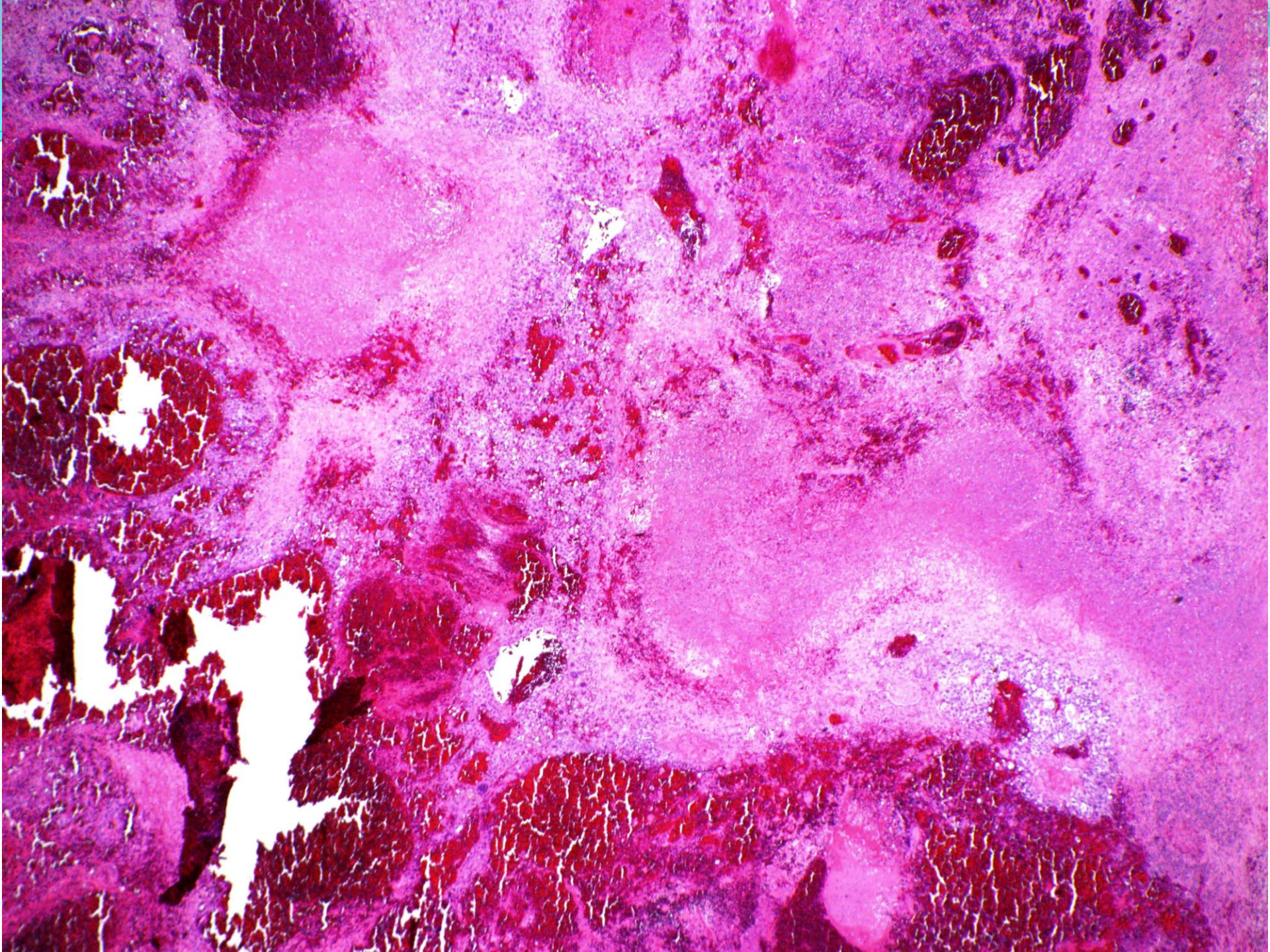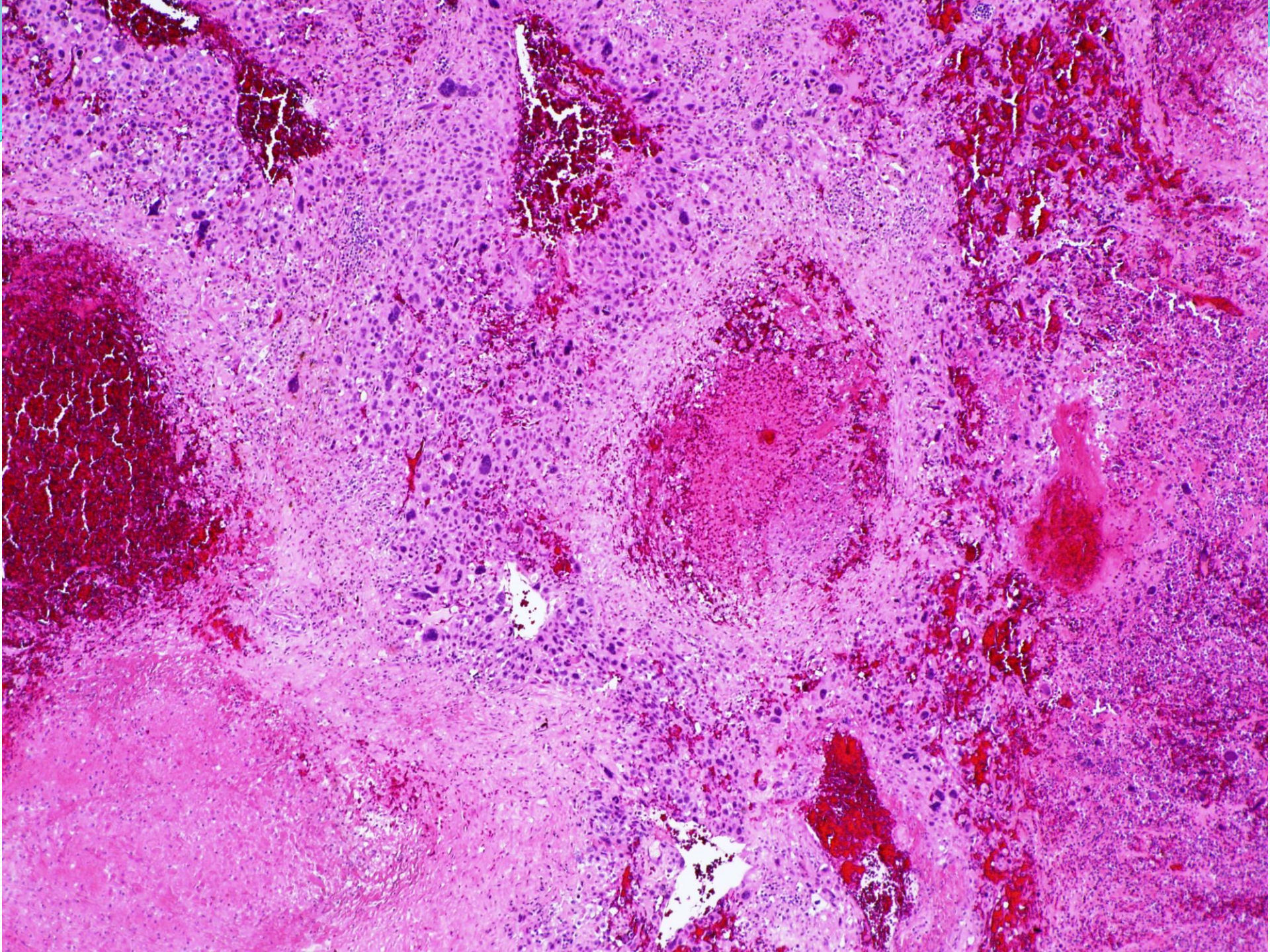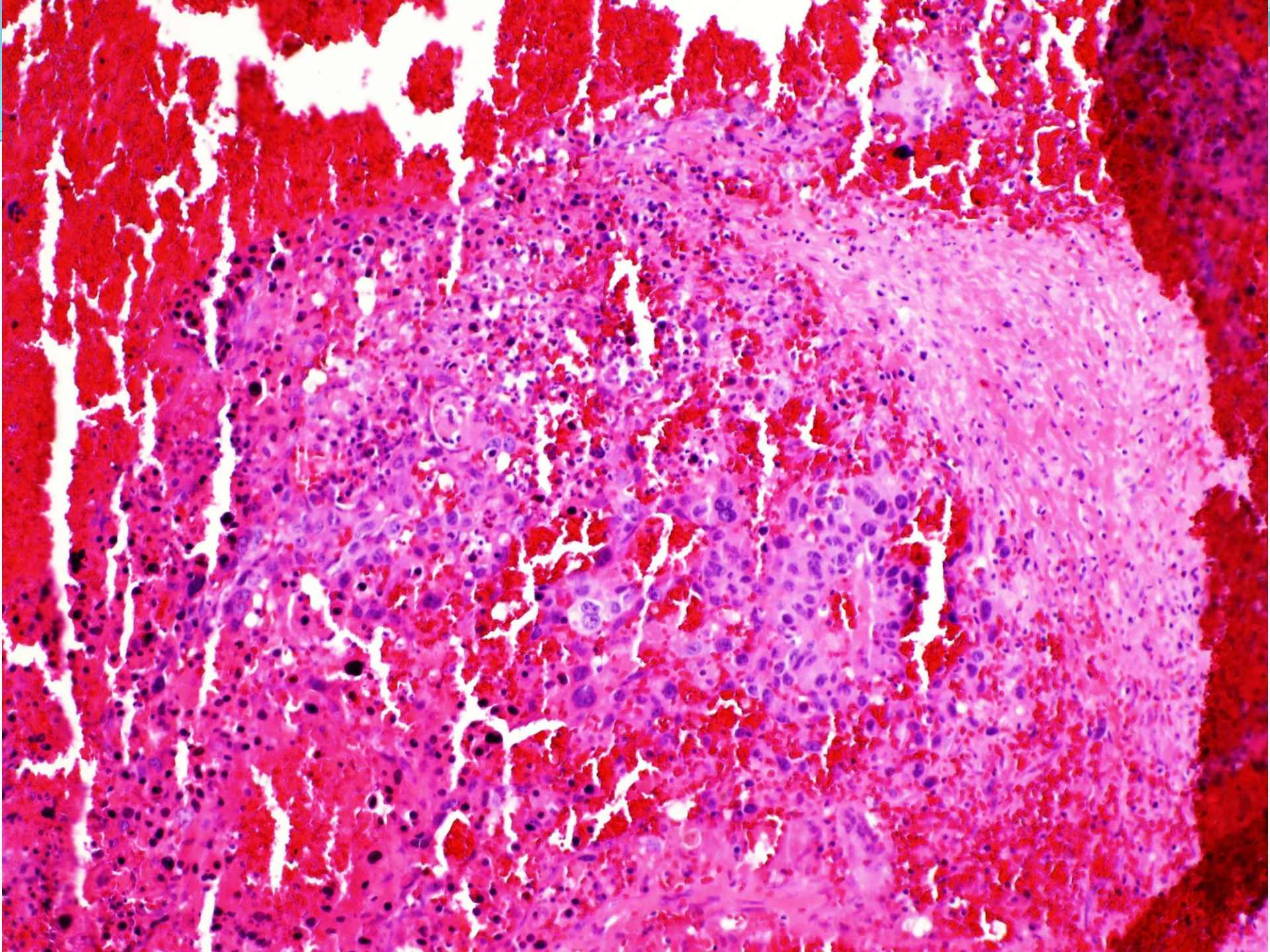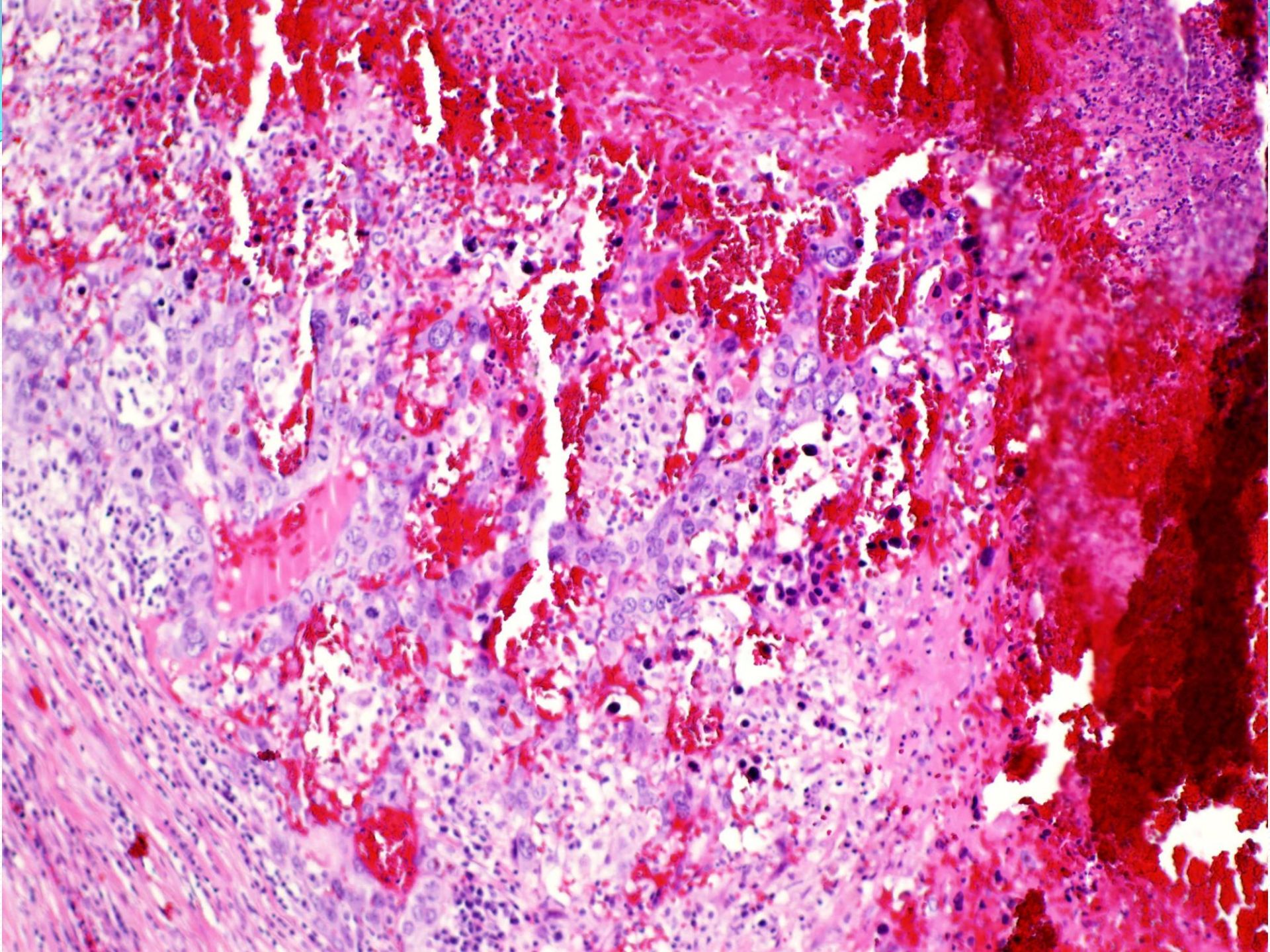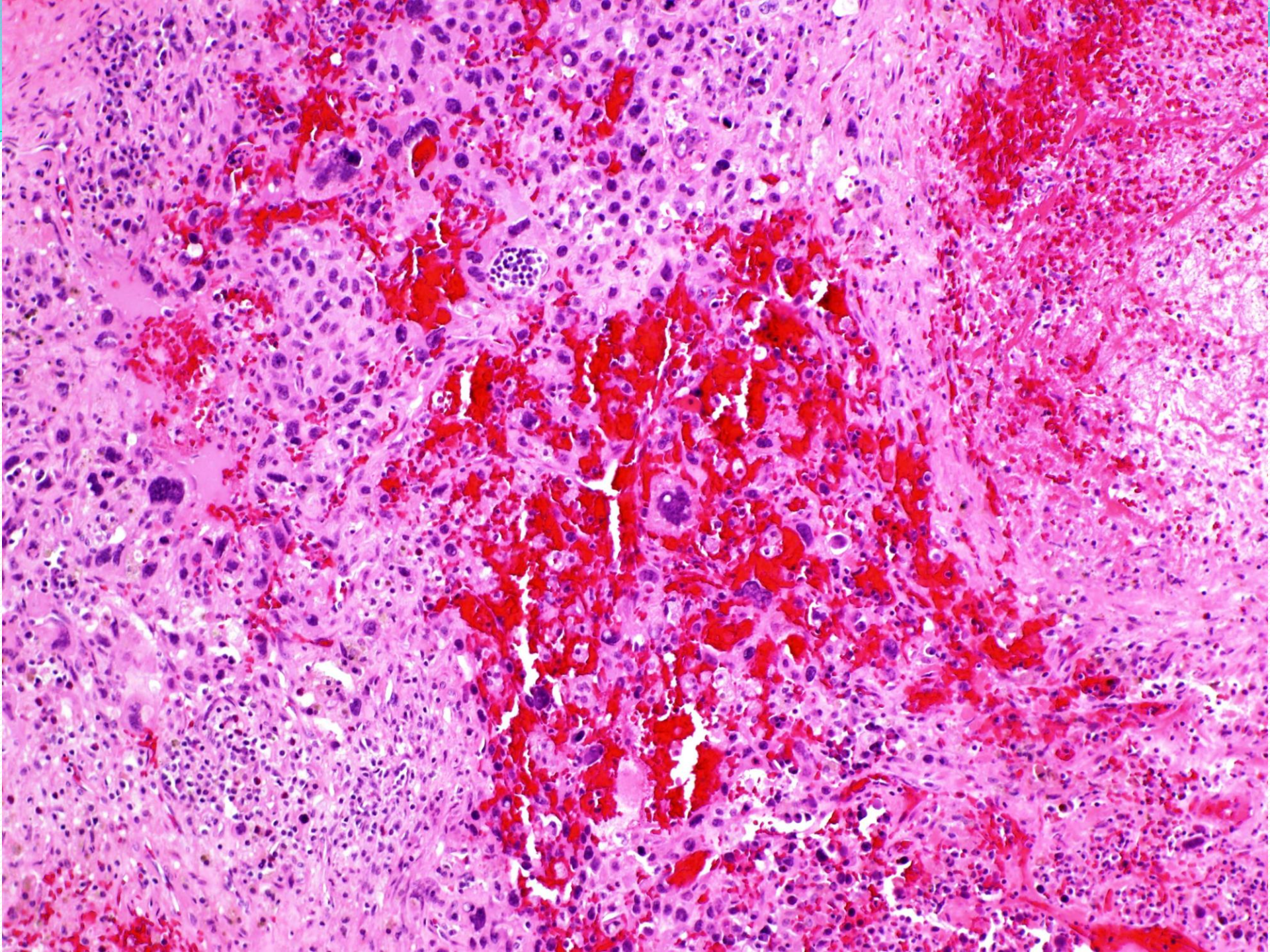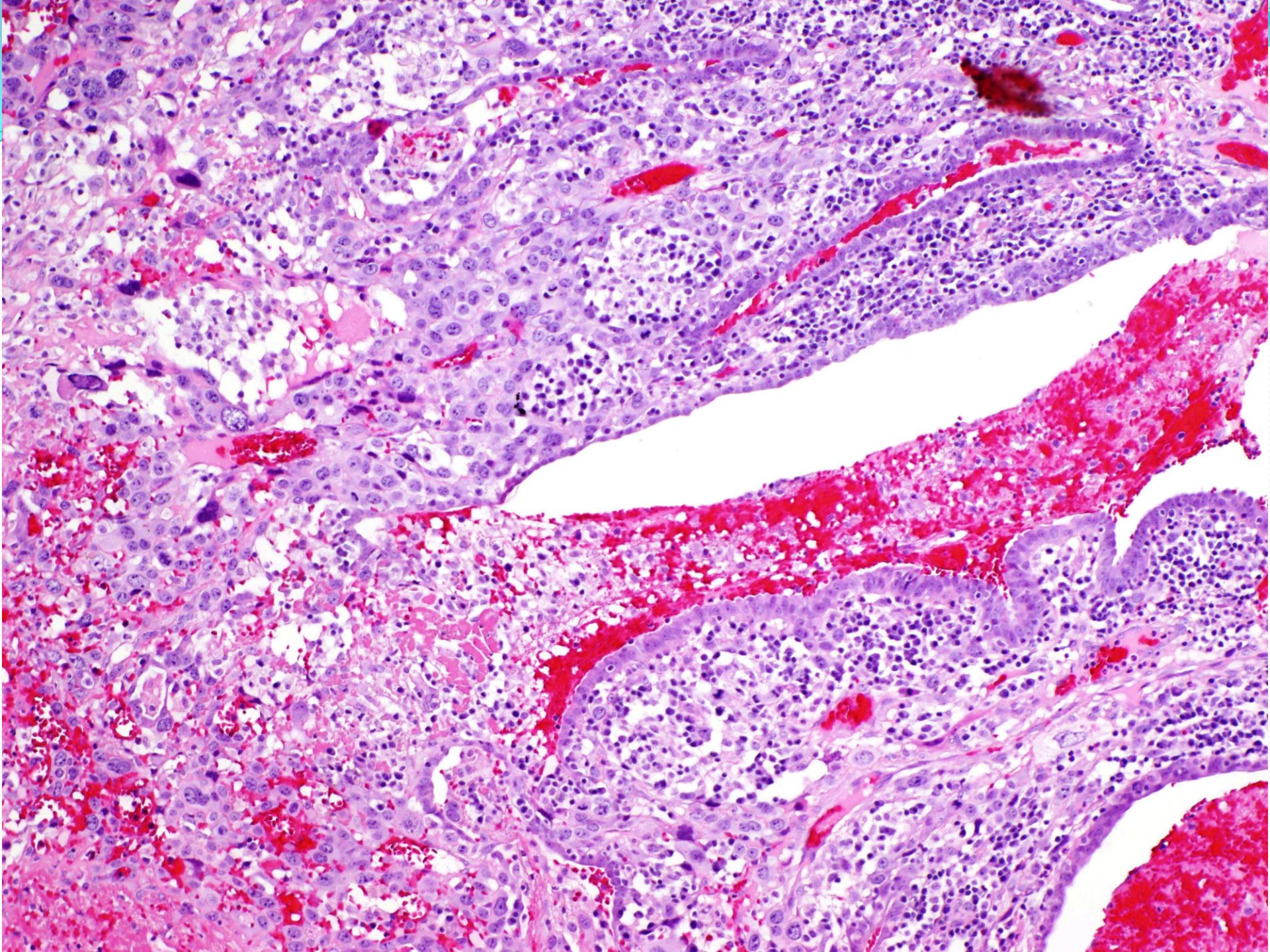
CASE III